

*images in clinical medicine*

## Basal cell carcinoma on the left cheek

**Boris Jančar**

*Department of Radiation Oncology, Institute of Oncology, Ljubljana, Slovenia*

A 91-year-old female patient was treated with irradiation for histologically confirmed basal cell carcinoma on the left cheek. The tumour, measuring 3 × 3 cm, with the depth of 2 cm, was extending up to the lower lid

of the left eye (Figure 1). Due to old age and poor physical condition, the patient was irradiated once a week in altogether three treatment sessions. She received a total equivalent dose of 70 Gy. On the fol-



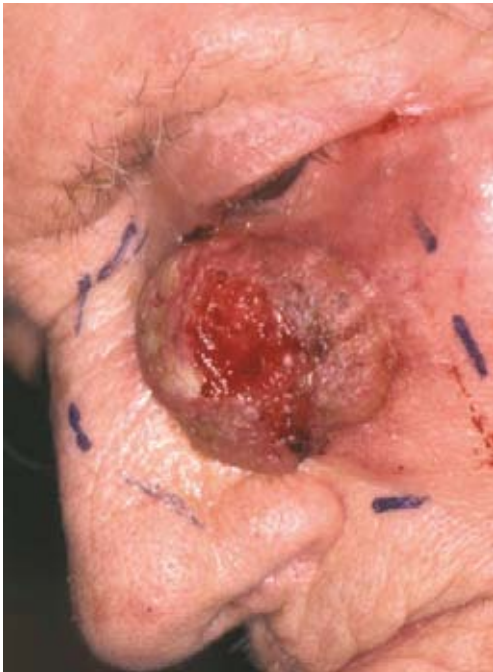

**Figure 1.** Basal cell carcinoma on the left cheek.



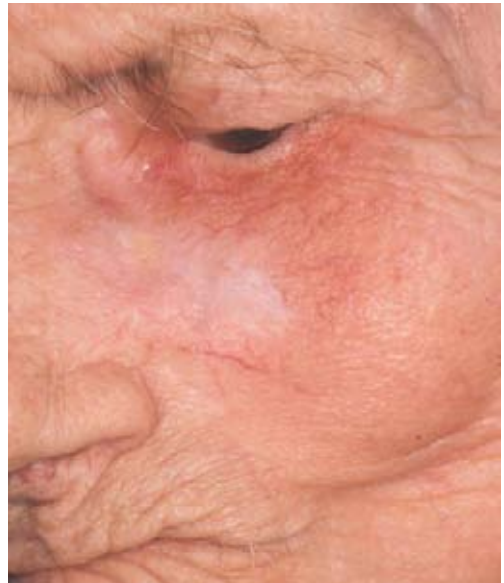

**Figure 2.** Left cheek 21 months after radiotherapy.

low-up control performed 9 months after the completed radiotherapy, it was noted that the tumour regressed completely. The photo was taken 21 months after irradiation (Figure 2).

The patient died from heart failure at the age of 94 years, 29 months after the completed therapy. At the time of her death, no recurrence of basalioma was observed.

Received 12 April 2007  
Accepted 19 April 2007

Correspondence to: Prim. Boris Jančar, MD, MSc, Department of Radiation Oncology, Institute of Oncology Ljubljana, Zaloška 2, Ljubljana, Slovenia; Phone; + 386 1 5879 295; Fax: + 386 1 5879 295; E-mail: bojanancar@onko-i.si